#### Date (*Phoenix dactylifera* L.) seeds extract mitigates the hepato-renal toxicities induced by monosodium glutamate in male albino mice

Rania Shams Eldeen Fakher Eldeen<sup>1,\*</sup>, Sabry Ali El-Naggar<sup>2,\*</sup>, Karim Samy El-Said<sup>3</sup>, Mona Elwan<sup>2</sup>, Fatma Wasal Sarhan<sup>1</sup>

<sup>1</sup> Nutrition and Food Science, Faculty of Specific Education, Tanta University, Egypt

<sup>2</sup>Zoology Department, Faculty of Science, Tanta University, Egypt

<sup>3</sup> Biochemistry Division, Chemistry Department, Faculty of Science, Tanta University, Egypt

### مجلة البحوث في مجالات التربية النوعية

معرف البحث الرقمي DOI: 10.21608/jedu.2022.170217.1766

المجلد الثامن العدد 42 . سبتمبر 2022

الترقيم الدولي

P-ISSN: 1687-3424 E- ISSN: 2735-3346

موقع المجلة عبر بنك المعرفة المصري <u>/https://jedu.journals.ekb.eg</u>

http://jrfse.minia.edu.eg/Hom

العنوان: كلية التربية النوعية . جامعة المنيا . جمهورية مصر العربية







# Date (*Phoenix dactylifera* L.) seeds extract mitigates the hepato-renal toxicities induced by monosodium glutamate in male albino mice

#### Abstract

Food additives like monosodium glutamate (MSG) are widely used; however, it causes several health problems. MSG may be administered safely if the negative effects are reduced by natural products. This study aimed to evaluate the phytochemical composition and the protective effect of *Phoenix dactylifera* seed extract (PDSE) against MSG hepato-renal toxicities in mice. The phytochemical compositions of PDSE were determined by quantitative method and GC/MS analysis. To determine the protective effect of PDSE, thirty-six male CD-1 mice were divided into three groups (n=12): The first group (Gp1) served as a negative control. Gp2 had administered with MSG (60 mg/kg) orally for 2 months. Gp3 had administered with MSG as in Gp2 then administered with PDSE (100 mg/kg) daily for two months. The results showed that the total phenolic and flavonoid contents of PDSE were 4.25  $\pm$  0.35 g GAE/100g DW and 2.67  $\pm$  0.16 g QUE/100g DW, respectively. The total antioxidant capacity was  $125 \pm 1.52$  mg/ml. In addition, DPPH % was 78 %. GC-MS analysis showed the presence of 11 phytochemical components of PDSE. Administration of MSG led to an increase in the percentage of body weight (53.56% Vs 74.67%). PDSE treatment led to a decrease in the % of b. wt (61.45%). MSG administration led to alterations in hematological, biochemical, and histological parameters. However, treatment with PDSE post MSG led to significant improvement of these parameters. Collectively, the study showed the potential therapeutic effect of PDSE against the hepato-renal toxicities induced by MSG.

**Keywords:** Natural products, Food additive, Toxicity, Ameliorative, Experimental Animals.

#### Introduction

In the food industry, food additives are used to enhance the taste, flavor, color, appearance, and texture of food (Moldes et al., 2017). As a taste enhancer and stabilizer, in processed foods, one of the most often used additives (E621) is monosodium glutamate (MSG). (Hajihasani et al., 2020). Along with being utilized in sauces, salad dressings, and meats, MSG is also used to prepare and store food. MSG can therefore be ingested in enormous amounts at one meal without the consumer being aware of it (Geraldine, 1982). Several studies have shown that long-term MSG use has negative effects on different organs, including the liver, kidney, pancreas, brain, and male gonads (Ortiz et al., 2006; Ugur Calis et al., 2016; Onakewhor et al., 2017). MSG also can cause several disorders such as obesity and diabetes (Hajihasani et al., 2020). MSG has been shown to have toxic effects on the kidney and liver (Nwaopara et al., 2008). Damage from MSG to several organs' mechanisms of action is related to the induction of oxidative stress (Umukoro et al., 2015). Increased levels of glutamine after MSG treatment may be the cause of lipid peroxidation (LPO) increment levels. By altering the cellular redox potential and encouraging lipogenesis, glutamine may start the oxidation of lipids (Malik and Ahluwalia, 1994).

Vital organs such as the testis, liver, kidney, lung, and spleen have glutamate receptors. The ingested glutamic acid might go to glutamate receptors and causes a negative or poisonous reaction in these tissues (Soliman, 2010). Therefore, some countries, including the United States, Mexico, and Canada have banned the use of MSG in the food industry due to rising concerns about the consumption of MSG and the risk of obesity. However, some other countries increased their consumption of MSG, especially in foods like soup, rice, noodles, and potatoes (Kazmi *et al.*, 2017). MSG may be administered safely if the negative effects are reduced by natural products (Suneetha *et al.*, 2013). Natural antioxidants have been shown to reduce the toxicity caused by MSG in several investigations (Beyreuther *et al.*, 2007). Shivasharan *et al.* (2013) exhibited the flower extract of *Calendula* 

officinalis had protective effects against oxidative stress caused by MSG and brain damage in mice. Hibiscus sabdariffa extract had anti-mutagenic properties against MSG-induced DNA damage in male Wistar mice, according to Gheller et al. (2017). Date (Phoenix dactylifera L.) is one of the most cultivated trees around the world. Date is commonly cultivated in both semiarid and dry areas (Bouhlali et al., 2018). From this, it can be calculated that around 863000 tonnes of seeds are thrown away each year as waste. Utilizing such a by-product could be crucial for date agriculture (Al-Farsi and Lee, 2008). Date seeds are used as an ingredient in traditional medicines to treat liver problems, ague, and toothaches. It has a great interest in biomedical applications due to its high content of bioactive compounds (Bouhlali et al., 2015). Through the modulation of anti-inflammatory, antioxidant, and anticancer activities, date seeds have shown therapeutic efficacy in the prevention of several types of disease (Rahmani et al., 2014). According to a study by Mohammad et al. (2014), date seed extract treatment dramatically boosted the paraoxonase and arylesterase activity in hypercholesterolemic mice. Therefore, the current study was carried out to determine the phytochemical compositions, antioxidant capacity, and the potential therapeutic effects of P. dactylifera seeds extract (PDSE) against the hepato-renal toxicity that induced by MSG in male mice.

#### Materials and methods

#### Chemicals

Monosodium glutamate (MSG) was purchased from Merck company (Germany). Gallic acid, quercetin, aluminum chloride, saponin, 2,2-diphenyl-1-picrylhydrazyl (DPPH), phosphomolybdenum were purchased from Sigma (St. Louis, Mo., USA). Aspartate and alanine aminotransferases (AST and ALT), urea, creatinine, superoxide dismutase (SOD), catalase (CAT), malondialdehyde (MDA), kits were purchased from Biodiagnostic Company, Cairo, Egypt.

#### Preparation of date seeds extract

Date seeds were taken from the date fruits bought from Tanta city, Egypt, then moved to the Faculty of Science, Tanta University. Seeds were washed twice before being dried in the shade. The dried seeds were ground in a mechanical mortar, and 50 g of the powder was added to 500 ml of 70% ethanol before being left for three days. The supernatants were filtered and left to dry to get the hydro-alcohol *P. dactylifera* seeds extract (PDSE) for further use (**El-Naggar** *et al.*, **2021**).

#### Determination of the phytochemical constitutes in PDSE

Total phenolic (TP), flavonoids, saponin, DPPH free radical scavenging activities, and total antioxidant capacity (TAC) were determined either by quantitative analysis in PDSE. According to **Miliauskas** *et al.* (2004), the TP contents from the extract were estimated. According to **Zhishen** *et al.* (1999), the total flavonoid concentration was determined using the chromatogram technique with aluminum chloride. Saponin content was estimated according to **Hiai** *et al.* (1976) method. For the determination of DPPH free radical scavenging activity, the method reported by **Asnaashari** *et al.* (2011) was used. Total antioxidant activity was estimated by phosphomolybdenum assay according to **Prior** *et al.* (2005).

#### Gas chromatography-mass spectrometry analysis

The chemical compositions of PDSE were determined using Thermo Scientific's Trace GC 1310-ISQ mass spectrometer (Alexandria, Egypt) with TG-5MS direct capillary column (30 m 0.25 mm 0.25 m film thickness). The temperature of the column oven was initially maintained at 50 °C, and then it was raised by 7 °C/min to 230 °C, held for 2 minutes, and then increased to the final temperature of 300 °C by 30 °C/min, held for 2 minutes. Temperatures of 270 °C and 260 °C, respectively, were maintained for the injector and MS transfer lines. As a carrier gas, helium was used at a 1 m/min constant flow rate. The Auto Sampler AS1300 with GC in the split mode automatically injected diluted samples of 1 µl with a 3-minute solvent delay. At 70 eV ionization voltages, full scan mode EL mass spectra were

collected over the range of m/z 45 -600. The temperature of the ion source was fixed at 200 °C. By comparing the components' retention times and mass spectra to those of the mass spectral databases WILEY 09 and NIST 11, the components were identified (**Qadir** *et al.*, **2017**).

#### **Experimental design**

Thirty-six male albino mice  $(20 \pm 2 \text{ g})$  were purchased from National Research Center (NRC, Cairo, Egypt). Five animals were housed in each cage, and they were kept in a 12 h/24 h dark/light cycle with controlled humidity and temperature. The animal care and use committee of Tanta University's Faculty of Science gave its approval for the experiments' conformity with ethical standards (IACUC-SCI-TU-0252). Mice were housed for a week before to the experiment to allow for acclimatization. Sixty male CD-1 mice were divided into three groups (n=12): The first group (Gp1) served as a negative control, and Gp2 was orally administered with MSG at 60 mg/kg. Gp3 had administered with MSG as in Gp2, then treated orally with PDSE (100 mg/kg) daily for two months. All mice were sacrificed, and the blood was collected for the hematological and biochemical analyses, The tissues of the liver and kidney were harvested and fixed for histopathological investigations.

#### Determination of body weight changes percentage

To determine the percentage of the body weight (% b.wt) change, weights were taken at the beginning (initial b.wt) and at the end of the experiment (final b.wt) for each group. The % b.wt was calculated as follows: (final b.wt – initial b.wt / initial b.wt) × 100 (**El-Naggar** *et al.*, **2021**).

## Determination of the hematological and the biochemical parameters

From the fresh blood samples of all groups, the electronic blood counter was used to calculate the total red blood cells (R.B.Cs), hemoglobin concentration (Hb g/dl), total platelets, white blood cells (W.B.Cs), and differential leucocyte counts. The activities of

AST, and ALT, levels of urea, and creatinine were measured in the serum samples. Additionally, the hepatic SOD, CAT activities, and MDA level were assessed using bio-diagnostic kits according to Nishikimi *et al.* (1972), Aebi (1984), and Esterbauer and Cheeseman, (1990), respectively.

#### Histopathological investigations

The liver and kidney tissue slices were immediately collected, finely cut, and preserved in 10% formalin for 24 hours following animal sacrifice under appropriate anesthesia using Iso-fluran (100%). After being cleansed, the tissue samples were dehydrated in increasing serial ethanol concentrations, and the surplus fixative was removed by cleaning with xylene thereafter. Paraffin wax was used to encase tissue slices. Haematoxylin and eosin (H&E) staining was applied to mounted sections of 5 m thickness for histopathological observations. Each organ's slides were created and examined for histopathological changes microscopically (**Bancroft and Layton, 2013**).

#### Statistical analysis

To assess the significant differences between treatment groups, an ANOVA with a one-way analysis of variance was used. To show the significant impact of therapy, the Tukey test was used to compare each group to the control group. The threshold for statistical significance was established as  $p \leq 0.05$ . All information is presented as mean SD.

#### RESULTS

#### Phytochemical compositions of PDSE

As shown in table 1, the results showed that the total phenolic and flavonoid contents of PDSE were 4.25  $\pm$  0.35 g GAE/100g DW and 2.67  $\pm$  0.16 g QUE/100g DW, respectively. Furthermore, the saponin level was 143.58  $\pm$  3.76 mg/100g DW. While the TAC was 125  $\pm$  1.52 mg/ml. In addition, DPPH % was 78 % and their IC<sub>50</sub>was 3.78  $\pm$  0.37 mg/ml.

Phytochemical analysis	Phoenix dactylifera L. seeds		
Total phenolic (g GAE/100g DW)	$4.25\pm0.35$		
Total flavonoids (g QUE/100g DW)	$2.67 \pm 0.16$		
Saponin (mg/100g DW)	$143.58 \pm 3.76$		
TAC (mg/ml)	$125 \pm 1.52$		
DPPH scavenging %	78 % ± 1.67		
IC <sub>50</sub> of DPPH (mg/ml)	$3.78 \pm 0.37$		

Table 1. Quantitative phytochemical analysis of Phoenix dactylifera seeds

DW: Dry weight, GAE: Gallic acid equivalent, QUE: Quercetin equivalent. TAC: Total antioxidant capacity, IC<sub>50</sub>: Inhibitory concentration 50%.

#### **GC-MS analysis of PDSE**

As shown in table 2, GC-MS analysis showed the presence of 11 phytochemical components of PDSE. The peak area (%) of dodeca-1,6-dien-12-ol, 6,10 dimethyl, 13-Tetradece-11-yn-1-ol, 12-Methyl-E,E-2,13-octadecadien-1-ol, 1-(cyclopropyl-nitro-methyl)-cyclopentanol, 8,11,14-Eicosatrienoic acid, (Z,Z,Z), Ethyl iso-allocholate, Octadecanoic acid, 9,10-epoxy-18 (trimethylsiloxy), methyl ester, 1-Heptatriacotanol, and 9,12,15-Octadecatrienoic acid, 2,3-dihydroxypropyl ester, (Z,Z,Z) were 13.10, 3.91, 3.39, 2.07, 2.48, 5.80, 2.53, 21.07, and 53.49%, respectively.

No.	RT (min.)	Name	M. F.	M. Wt	Peak area %
1	24.61	11-Dodecen-2-one	$C_{12}H_{22}O$	182	1.03
2	25.51	2-methyl-10-undecenal	$C_{12}H_{22}O$	182	1.14
3	26.83	Dodeca-1,6-dien-12-ol, 6,10 dimethyl	C <sub>14</sub> H <sub>26</sub> O	210	3.10
4	27.46	13-Tetradece-11-yn-1-ol	C <sub>14</sub> H <sub>24</sub> O	208	3.91
5	31.04	12-Methyl-E,E-2,13-octadecadien- 1-ol	C <sub>19</sub> H <sub>36</sub> O	280	3.39
6	31.41	1-(cyclopropyl-nitro-methyl)- cyclopentanol	C <sub>9</sub> H <sub>15</sub> NO <sub>3</sub>	185	2.07
7	31.97	8,11,14-Eicosatrienoic acid, (Z,Z,Z)	$C_{20}H_{34}O_2$	306	2.48
8	32.61	Ethyl iso-allocholate	$C_{26}H_{44}O_5$	436	5.80
9	33.27	Octadecanoic acid, 9,10-epoxy-18 (trimethylsiloxy), methyl ester	$C_{22}H_{44}O_4Si$	400	2.53
10	33.87	1-Heptatriacotanol	C <sub>37</sub> H <sub>76</sub> O	536	21.07
11	34.22	9,12,15-Octadecatrienoic acid, 2,3- dihydroxypropyl ester, (Z,Z,Z)	$C_{21}H_{36}O_4$	352	53.49

Table 2. GC-MS analysis of Phoenix dactylifera seeds extract.

RT: Retention time, M.F.: Molecular formula, M.Wt: Molecular weight.

#### Effects of PDSE treatment on the % of the body weight change

The results treatment of mice with MSG led to significant increase  $(p \le 0.05)$  in the % of b.wt change (74.67%), when compared to the negative control group (53.56%). The MSG-treated mice that were received PDSE showed a reduction  $(p \le 0.05)$  in the % b.wt change (61.45%) when compared to the MSG-treated mice alone (Figure 1).

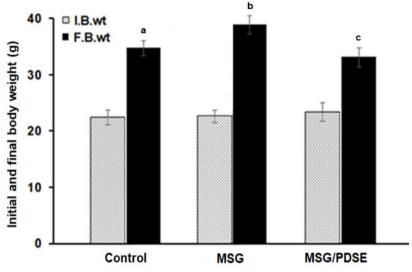

**Figure 1**. Initial (I.B.wt), final body weight (F.B.wt) and % b.wt changes in the different groups under the study.

### Impact of the treatment with PDSE on the hematological changes of MSG-treated mice

As compared to the control group, hemoglobin (Hb) concentration and total red blood cell (R.B.C.) counts were decreased in the MSG-treated mice ( $p \le 0.05$ ). The total platelets count was considerably higher ( $p \le 0.05$ ) in the MSG-treated mice when compared to their control. Treatment of MSG-treated mice with PDSE, however, restored the values of R.B.Cs and Hb close to the normal values (Table 3A). When compared to the control group, the MSG-treated mice showed a significantly higher total white blood cell (W.B.C.) count ( $p \le 0.05$ ). Treatment of MSG-treated mice with PDSE, however, restored their count near the control group (Table 3B).

Groups	<b>RBCs</b> (x10 <sup>6</sup> /µL)	Hb (g/dL)	Platelets (x10 <sup>3</sup> /µL)
Control	$9.576 \pm 1.25^{a}$	$13.87 \pm 1.89^{a}$	$745\pm78^{a}$
MSG	$6.21 \pm 1.19^{b}$	$10.21 \pm 1.23^{b}$	$967 \pm 86^{b}$
MSG/PDSE	$8.58 \pm 0.98$ <sup>a</sup>	$12.89 \pm 1.16^{a}$	$857 \pm 75^{\circ}$

**Table 3A.** The total count of RBCs, Hb levels, and the total platelets count in different groups under the study.

The values represented means  $\pm$  S.D.; means that do not share a letter were significantly different (*p*<0.05). MSG: Monosodium glutamate, PDSE: *Phoenix dactylifera* seeds extract, RBCs: Red blood cells, Hb: Hemoglobin.

Table 3B. Total WBCs count and differential count in different groups under the study.

Crowns	WBCs (×10 <sup>3</sup> /ul)	% of the differential count			
Groups		Neut.	Lymph.	Mono.	
Control	$7.45 \pm 1.13^{a}$	$24.51 \pm 2.15^{a}$	$83.76 \pm 4.36^{a}$	$2.87 \pm 0.63^{a}$	
MSG	$13.76 \pm 0.95$ <sup>b</sup>	$18.75 \pm 0.96^{b}$	$89.97 \pm 6.14^{b}$	$2.53 \pm 1.24^{\text{ b}}$	
MSG/PDSE	$8.95 \pm 1.02^{a}$	$12.93 \pm 1.21^{a}$	$82.65 \pm 3.95^{a}$	$3.27 \pm 0.79^{a}$	

The values represented means  $\pm$  S.D.; means that do not share a letter were significantly different (*p*<0.05). MSG: Monosodium glutamate, PDSE: *Phoenix dactylifera* seeds extract, WBCs: White blood cells.

### Effect of PDSE treatment on the liver and kidney functions of MSG-treated mice

MSG treatment led to a significant increase in the serum activities of AST and ALT as compared to the control group. Treatment with PDSE after MSG, however, decreased liver function transaminases (AST and ALT) activities compared to mice that were treated with MSG alone. Serum creatinine and urea levels were increased ( $p \le 0.05$ ) in the MSG-treated mice, however, PDSE treatment post-MSG administration resulted in an improvement in their levels (Figure 2).

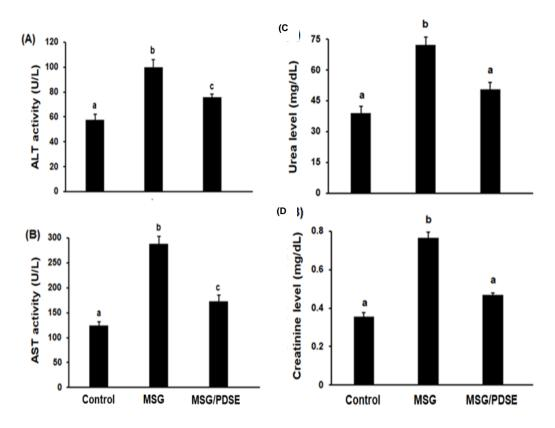

**Figure 2.** Serum transaminases (ALT, AST) activities and kidney function biomarkers in the different groups under the study, ALT (A), AST (B), Urea (C), and creatinine (D) levels.

### Impact of the treatment with PDSE on the antioxidants/oxidants status

As shown in figure 3, SOD and CAT activities were markedly decreased in the MSG-treated mice; however, MDA levels were increased when compared to their levels in normal control mice. Treatment of MSG-administered mice with PDSE led to a significant increase in the SOD and CAT activities a significant decrease in the level of MDA ( $p \le 0.05$ ).



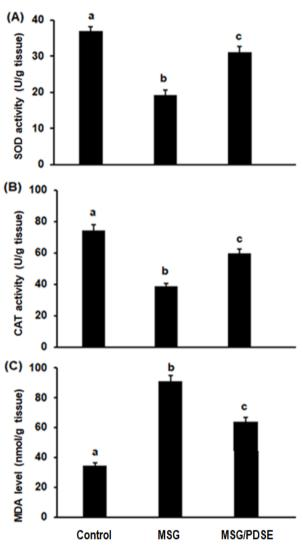

**Figure 3.** Hepatic antioxidants/oxidants biomarkers (SOD, CAT, and MDA) in the different groups under the study, SOD activity (A), CAT activity (B), and MDA levels (C)

## Effect of the treatment with PDSE on hepatic and renal architectures from MSG-toxicity

Hepatic lobulation and normal liver architecture were seen in the liver of the control group. Kupffer cells-containing endothelium layer cells cover the narrow blood sinusoids that alternate with the hepatic strands. Hepatocytes have a polyhedral shape and contain homogeneously pigmented granular cytoplasm. The spherical nuclei of the hepatic cells are centrally placed, have a defined nuclear envelope, and have one or more conspicuous nuclei, occasionally along with a significant number of chromatin granules (Figure 4a). Liver sections of PDSE treated group showed hepatic architecture with a normal-like configuration; normal cords of hepatocytes radiating from a normal central vein with normally organized nuclei, others with megakaryocytic ones blood sinusoids with distinctive Kupffer cells that and phagocytose (Figure 4b). Several histopathological observations were noticed in liver sections of MSG administered mice. represented by pronounced disarray of the hepatic architecture and irregular distribution of hepatic cords around the congested and dilated central veins, some nuclear changes were noticed like karyolitic ones and blood sinusoids were irregular with distinct and activated phagocytic Kupffer cells (Figure 4c). Treatment of MSG-administerd mice with PDSE showed an improvement of the hepatic structure evidenced by normal radiating hepatocytes with normal central nuclei with homogenous cytoplasm and normal central vein. Few histopathological alterations were noticed were represented by few numbers of hepatocytes degenerated with cytoplasmic vacuolation and blood sinusoids with activating Kupffer cells (Figure 4d).

In control kidney sections, the glomerulus is bordered by two layers of epithelium and the Bowman's capsule in the renal parenchyma, which has a normal histological structure. The glomeruli are oval and circular, and simple epithelia surrounded the proximal convoluted tubules. These epithelia possessed an acidophilic cytoplasm and a profusion of microvilli at the apex that produced a brush-like border. Simple cuboidal epithelium lined the distal convoluted tubules (Figure 5a). The cortex that contains glomeruli in the PDSE-treated animals has a normal Bowman's space and most renal tubules appear normal; however, a small number of tubules have degenerated with the destruction and degeneration of their lining epithelia (Figure 5b). Kidney sections of mice administered with MSG showed disorganized kidney anatomy; disorganized glomeruli with irregular Bowman's space, normal renal tubule counts are low, others are poorly distinguished and destruction of its lining epithelia with intermixed contents and severe intratubular hemorrhage was noticed (Figure 5c). Kidney sections of mice administered with MSG and treated with PDSE showed improvement of the renal profile represented by normal and organized glomeruli and mostly normal renal tubules were normal with normal lining epithelia, few ones are destructed and few intratubular hemorrhage and leukocytic infiltration were observed (Figure 5d).

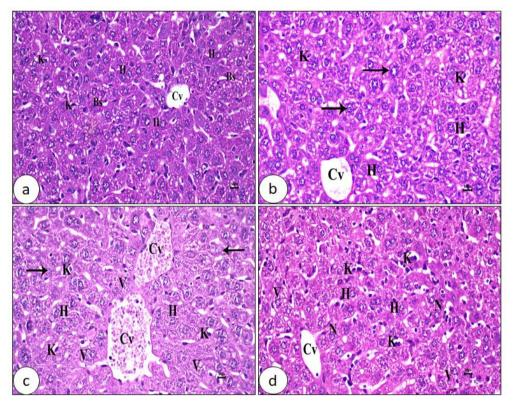

**Figure 4.** Photomicrographs of liver sections of different experimental groups stained with H&E. a). Liver section of control mice showing normal hepatic architecture; normal central veins (Cv), hepatocytes are organized in hepatic cords (H) with normal centric nuclei with homogenous cytoplasm, normal blood sinusoids with normal Kupffer cells (K). b) Liver section of PSDE-treated mice exhibits a slightly widening central vein (Cv), normal radiating hepatocytes (H) with normal central nuclei, some hepatocytes with megakaryocytic ones (arrows), irregular blood sinusoids with distinct phagocytic Kupffer cells (K). c) Liver section of mice administered with MSG showing marked disorganization of hepatic architecture; dilated congested central veins (Cvs), few numbers of hepatocytes are normal (H), other hepatocytes with cytoplasmic vacuolation (V) and karyolitic nuclei (arrows), blood sinusoids with activated Kupffer cells (K). d) Liver section of mice administered with MSG and treated with PDSE showing

improvement of the hepatic architecture; normal central vein (Cv), normal radiating hepatocyte (H), few number of hepatocytes with vacuolated cytoplasm (V) and blood sinusoids with activated Kupffer cells (K) (X 400).

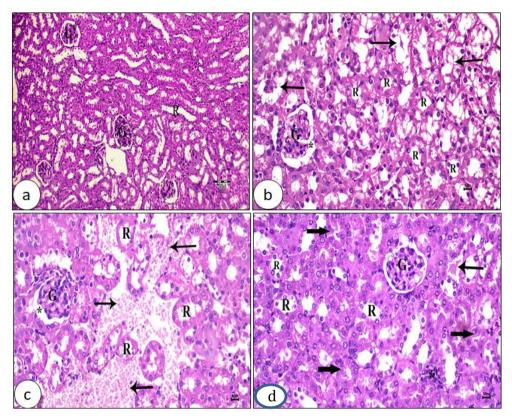

Figure 5. Photomicrographs of kidney sections of different experimental groups stained with H&E. a) Renal cortex of mice in the control group has a normal body structure of renal glomeruli (G) with regular Bowman's space (\*) and normal renal tubules (R). b) Kidney section of PDSE-treated mice exhibits the normal structure of the renal architecture; normally organized glomeruli (G) with regular Bowman's space (\*), mostly renal tubules are normal (R), few numbers are damaged (arrows) with atrophy and destruction of their lining epithelia. c) Kidney section of mice administered with MSG showing disorganized kidney anatomy; disorganized glomeruli with irregular Bowman's space (\*), few numbers of renal tubules are normal (R), others are distinguished with intermixed contents, severe intratubular poorly hemorrhage was noticed (arrows). d) Kidney section of mice administered with MSG and treated with PDSE exhibits mild improvement; organized glomeruli (G), mostly renal tubules are normal (R), few numbers are damaged (thick arrow), few intratubular hemorrhages (arrow) and mononuclear infiltration were observed (\*) (X 400).

#### DISCUSSION

Monosodium glutamate (MSG) is a food additive used in the food industry for processed meat, canned goods, chips, crispy chicken, noodles, seasonings, and fast food at chain restaurants (**Hajihasani** *et al.*, **2020**). Using MSG as a food additive in higher doses, for longer periods causes considerable toxic effects on vital organs, which ultimately results in cellular damage (**Othman and Bin-Jumah**, **2019**). For instance, the high dose of MSG has been linked to a number of health problems, including brain cells destruction, an increase in heart rate, and the development of Alzheimer's disease (**Prastiw** *et al.*, **2015; Lopez-Miranda** *et al.*, **2015; Miranda** *et al.*, **2017**). To overcome the toxicity of several food additives, natural ingredients are thought to be promising agents.

The by-product of the date makes up about 10% to 15% of the fruit weight (Hussein et al., 1998). These by-products were proven as antidiabetic, antioxidant, and antiviral agents (El-Fouhil et al., 2010; Habib et al., 2011). In addition, a previous study reported that the PDSE has tremendous promise for pharmaceutical applications, including the development of antibacterial and anticancer drugs (Dhevi et al., 2017). These therapeutic potentials could be due to their different effective phytochemical components including phenolic, flavonoids, and saponin. The date seed contains alkaloids, flavonoids, tannins, saponins, phenol, and sterols (Abiola et al., 2016). The current study reported that PDSE has a potent antioxidant activity due to the presence of high contents of polyphenolic compounds. These findings were in agreement with the study by Abiola et al. (2016). The analysis of GC-MS showed the presence of various phytochemical components in PDSE. Azmat et al. (2010) and Benmeddour et al. (2013) showed that the PDSE contains some steroids, terpenoids, cinnamic acid and its derivatives.

The results showed that MSG caused a notably higher % of b.wt change. It has been reported that MSG has some harmful effects on human and animal tissues through the induction of oxidative stress in different body organs (Husarova and Ostatnikova, 2013; Henry-Unaeze, 2017). The current study was in harmony with Kumbhare *et al.* (2015) and Ahmed (2016) who revealed a

significant increase in body weight in MSG-treated rats as compared to the non-treated group. The treatment with PDSE post-MSG administration showed a significant decrease in the % b.wt change. This could be due to the potent antioxidant effect of PDSE to decrease the oxidative stress induced by MSG administration. This finding was consistent with **Mohamed** *et al.* (**2021**) who examined the effects of tannic acid protection against MSG toxicity on body weight in adult male rats. Moreover, the study reported that treatment of mice with MSG led to a significant decrease in the total R.B.Cs count, Hb concentration, and an increase in the total W.B.Cs count. Similarly, **Ghadhban**, (**2017**) reported that adult rats exposed to MSG had significant increases in body weight, W.B.Cs count.

The degree of hepatic toxicity induced by MSG was detected by measuring the serum activities of hepatic enzymes (AST and ALT) (Ahmed et al., 2019). The present results showed that the serum ALT and AST activities significantly increased after MSG administration. However, the treatment with PDSE after MSG administration decreased ALT and AST activities. Furthermore, the serum levels of urea and creatinine were dramatically elevated in the MSG-treated mice, whereas they were significantly reduced in the PDSE-treated mice. More recently, Bouhlali et al. (2021) found that the administration of different dates seeds varieties extracts significantly reduced the levels of AST, ALT and ALP in a dose-dependent manner in paracetamol-induced liver toxicity rats. The restoration of liver function parameters by PDSE toward the normal values indicated that PDSE might have a protective effect against MSG toxicity might be attributed to their strong antioxidant capacity, preserving the hepatocellular membrane structural integrity and stabilizing plasma membranes which prevent liver injury (Bouhlali et al., 2021).

Natural antioxidants have been shown to reduce the toxicity caused by MSG in several investigations (**Beyreuther** *et al.*, **2007**). MSG-treated mice showed a significant increase in the MDA levels while the SOD and CAT activities decreased significantly. **Henry-Unaeze**, (**2017**) reported that MSG causes oxidative stress, which has negative effects on both human and animal tissues. However, the treatment of the MSG-treated mice with PDSE led to an improvement in antioxidant/oxidants status. These observations were in agreement with a previous study, which reported the enhancement of antioxidant enzyme activities upon administration of PDSE in experimental animals (Al-Qurainy *et al.*, 2017).

The administration of MSG led to histological changes in the liver and renal tissues. It has been reported that MSG was able to induce toxic effects on the kidney and liver (Nwaopara et al., 2008). This could be due to the ability of MSG to increase reactive oxygen species (ROS) generation leading to oxidative damage in many tissues. Increased levels of glutamine after MSG treatment may be the cause of lipid peroxidation (LPO) increment levels. By altering the cellular redox potential and encouraging lipogenesis, glutamine may start the oxidation of lipids (Malik and Ahluwalia, 1994). LPO due to MSG administration might cause morphological abnormalities in liver and kidney tissues. These findings were consistent with the previous study by El-Hashash (2021). While MSG-administered and PDSE treatment led to improvement in the liver and kidney architectures. In traditional medicine, the powdered form of date seeds is used for dealing with liver diseases due to its high content of bioactive compounds (Bouhlali et al., 2015). Furthermore, El-Naggar et al. (2021) reported that treatment with PDSE revealed marked improvement in hepatic and renal cellularity.

The result of this study demonstrated that date seed extract serves as a good source of natural antioxidants and were effective in preventing the deleterious effects of MSG administration, by improving liver and kidney functions as well as enhancing antioxidant status. The efficacy of PDSE might be attributed to its phenol, flavonoid contents and its strong antioxidant capacity which may support the traditional uses of date seeds and as functional foods. In conclusion, the current investigation showed the possible ameliorative impact of PDSE against the hepato-renal toxicities induced by MSG through the improvement of hematological, biochemical, and histopathological alterations.

#### **Conflicts of Interest**

There were no conflicts of interest to declare.

مستخلص نوى التمر (Phoenix dactylifera L.) يقلل من السمية الكبدية الكلوية المستحدثة بجلوتامات أحادي الصوديوم في ذكور الفئران البيضاء رانيا شمس الدين فخر الدين<sup>1</sup> صبري علي النجار<sup>2\*\*</sup> كريم سامي السعيد<sup>3</sup> منى علوان<sup>2</sup> فاطمة وصال سرحان<sup>1</sup>

 التغذية و علوم الأطعمة، قسم الاقتصاد المنزلي، كلية التربية النوعية، جامعة طنطا، مصر
 قسم علم الحيوان، كلية العلوم، جامعة طنطا، مصر
 شعبة الكيمياء الحيوية، قسم الكيمياء، كلية العلوم، جامعة طنطا، مصر

تعتبر جلوتامات أحادى الصوديوم (MSG) مادة مضافة غذائية شائعة الإستخدام، على الرغم من المشاكل الصحية المتعددة التي تسببها. هذا وتقلل المنتجات الطبيعية من هذه الآثار الضارة لها. وتهدف هذه الدر اسة الى تحديد المركبات الفيتوكيميائية ومضادات الأكسدة والتأثير العلاجى لمستخلص نوى التمر على السمية المستحدثة بجلوتامات أحادى الصوديوم في الفُنَّر إن. وقد تم تحديد المركبات الفيتوكيميائية بكل من الطرق القياسات الكمية ومقياس الطيف الغاز الكروماتوجرافي و لتحديد الأثار العلاجية تم إستخدام ستة وثلاثين من ذكور الفئران وتم تقسيمها إلى ثلاث مجموعات (ن = 12)، حيث أن تم استخدام المجموعة الأولى كمجموعة ضابطة سالبة. وحقنت المجموعة الثانية جلوتامات أحادي الصوديوم (60 مجم / كجم) عن طريق الفم لمدة شهرين. وتم إعطاء المجموعة الثالثة جلوتامات أحادي الصوديوم كما في المجموعة الثانية ثم حقنت بمستخلص نوى البلح (100 مجم / كجم) يوميًا لمدة شهرين. أظهرت النتائج أن إجمالي محتويات الفينول والفلافونويد لمستخلص نوى البلح (4.25 ± 0.35 جم و2.67 ± 0.16 جم لكل 100 جم من الوزن جاف)، على التوالي. وكانت السعة الكلية لمضادات الأكسدة (125 ± 1.52 مجم/مل). وأظهر تحليل مقياس الطيف الغاز الكروماتوجرافي وجود 11 مكونًا كيميائيًا نباتيًا من مستخلص نوى البلح. أدى إعطاء جلوتامات أحادي الصوديوم إلى زيادة نسبة وزن الجسم (53.56٪ مقابل 74.67٪). وأدى العلاج بمستخلص نوى البلح إلى انخفاض معنوى في نسبة وزن الجسم (61.45٪). وقد حدثت تغبير ات في الدلائل الدموية و الكيميائية الحبوية و النسيجية نتيجة لحقن جلو تامات أحادي الصوديوم. وقد أدى العلاج بمستخلص نوى البلح بعد إعطاء جرعات من الجلوتامات أحادي الصوديوم إلى تحسن كبير في هذه المعابير. والخلاصة أن العلاج بمستخلص نوى البلح قد ادى الى تحسن في كل من أنسجة الكبد والكلى في الفئران التي تجرعت بجلوتامات أحادي الصوديوم

الكلمات المفتاحية: منتجات طبيعية، إضافات غذائية، سمية، تحسن، حيوانات تجارب.

#### REFERENCES

- Abiola, M. A.; Sarah, O.; Osasenaga, M.; Okikiola, H. D. and Omotayo M.O. (2016). Phytochemical, minerals and free radical scavenging profiles of *Phoenix dactilyfera* L. seed extract. *Journal of Taibah University Medical Sciences*, 11: 1-6.
- Aebi, H. (1984): Catalase in vitro. Methods Enzymology, 105: 121-126.
- Ahmed, M. M. H. (2016). 'Effect of some food additives consumption on the body weight and toxicity and the possible ameliorative role of green tea extract'. *Middle East Journal of Applied Sciences*, 6 (4): 716-730.
- Ahmed, R.R.; Abdul-Hamid, M.; Galal, S.R. and Hamdalla, H.M. (2019). 'Monosodium glutamate-induced liver microscopic and bio-chemical changes in male rats and the possible amendment of quercetin'. *Egyptian Journal of Zoology*, 71:44-55.
- Al-Qurainy, F.; Khan, S.; Tarroum, M.; Nadeem, M.; Alansi, S.; Alshameri, A. (2017). Biochemical and Genetical Responses of *Phoenix dactylifera* L. to Cadmium Stress. *BioMed Research International 2017:1-9.*
- Al-Farsi, M. A. and C. Y. Lee. (2008). Nutritional and functional properties of dates: A review. *Crit. Rev. Food Sci, Nutr.*, 48: 877-887.
- Asnaashari, S.; Dadizadeh, E.; Talebpour, A. H.; Eskandani, M, and Nazemiyeh H. (2011). Free Radical Scavenging Potential and Essential Oil Composition of the Dorema glabrum Fisch. C.A. Mey Roots from Iran. *BioImpacts*, 1(4): 241-244.
- Azmat, S. I.; Rehana, R.; Munawwer, M. and Ahmad, V. (2010). GC-MS analysis of n-hexane extract from seeds and leaves of *Phoenix dactylifera* L. *Journal of the Chemical Society of Pakistan, 32: 672-676.*
- Bancroft, J. D. and Layton, C. (2013). The hematoxylins and eosin. In Suvarna SK, Layton C, Bancroft JD, eds. Bancroft's theory and practice of histological techniques

(7th ed., chapter 10). Oxford: Churchill Livingstone Elsevier, 173-186

- Benmeddour, Z.; Mehinagic, E.; Le Meurlay, D. and Louaileche, H. (2013). Phenolic composition and antioxidant capacities of ten Algerian date (*Phoenix dactylifera* L.) cultivars: a comparative study. Journal of Functional Foods, 5: 346–354.
- Beyreuther, K.; Biesalski, H. K. Fernstrom, J. D.; Grimm, P.; Hammes, W. P. and Heinemann U. (2007). Consensus meeting: monosodium glutamate - an update. *Eur J Clin Nutr.*, 61: 304-313.
- Bouhlali, E. D. T.; Derouich, M.; Hmidani, A.; Bourkhis, B.; Khouya, T.; Filali-Zegzouti, Y. and Alem, C. (2021). Protective Effect of Phoenix dactylifera L. Seeds against Paracetamol-Induced Hepatotoxicity in Rats: Α Comparison with Vitamin C. The Scientific World Journal, 2021. Article 6618273. ID pages 7 https://doi.org/10.1155/2021/6618273.
- Bouhlali, E. D.; Alem, C. and Ennassir, J. (2015). Phytochemical compositions and antioxidant capacity of three date (Phoenix dactylifera L.) seeds varieties grown in the Southeast Morocco. *Saudi Soci. Agri. Sci., CC BY-NC-ND 4.0.*
- Bouhlali, E. D. T.; Hilaly, J.; El Ennassir, J.; Benlyas, M.;
  Alem, C.; Amarouch, M. Y. and Filali-Zegzouti
  Y. (2018). Anti-inflammatory properties and phenolic profile of six Moroccan date fruit (*Phoenix dactylifera* L.) varieties. J. King Saud Univ. Sci., 30: 519-526.
- Dhevi Vs, R., Segaran, G., Shankar, S., Settu, S., Ravi, L. (2017). Bioactivity of *Phoenix dactylifera* seed and its phytochemical analysis. *International Journal of Green Pharmacy*, 11:6.
- El-Fouhil, A. F.; Ahmed, A. M. and Darwish, H. H. (2010). Hypoglycemic effect of an extract from date seeds on diabetic rats. *Saudi Med J.*, 31:747–751.
- Esterbauer, H.; and Cheeseman, K. H. (1990). Determination of aldehydic lipid peroxidation products: malonaldehyde

and 4-hydroxynonenal. *Methods Enzymology*, 186: 407–421.

- El-Naggar, S. A.; Ayyad, E. K.; Kandyel, R. M. and Salem, M. L. (2021). *Phoenix dactylifera* seed extract ameliorates the biochemical toxicity induced by silver nanoparticles in mice. *International Journal of Cancer and Biomedical Research*. 5(4): 73-84.
- Geraldine F. S. (1982). Management of monosodium glutamate toxicity. *Journal of Asthma*, 19:2, 105-110.
- Ghadhban, R. (2017). Effects of monosodium glutamate on some hematological parameters in adult rats. *Indian Journal of Applied Research*, 7: 689-690.
- Gheller, A. C.; Kerkhoff, J.; Vieira Junior, G. M.; de Campos, K. E. and Sugui, M. M. (2017). Antimutagenic effect of *Hibiscus sabdariffa* L. aqueous extract on mice treated with monosodium glutamate. *Sci World J. 2017: 1-8.*
- Habib, H. M. and Ibrahim, W. H. (2011). Effect of date seeds on oxidative damage and antioxidant status in vivo. J Sci Food Agric., 91:1674–1679.
- Hajihasani, M. M.; Soheili, V.; Zirak, M. R.; Sahebkar, A. H. and Shakeri, A. (2020). Natural products as safeguards against monosodium glutamate-induced toxicity. *Iran J Basic Med Sci.*, 23:416-430.
- **El-Hashash, S.A. (2021).** Spirulina as anti-obesity and hepatorenal protective agent in MSG - exposed female rats. *Alexandria Science Exchange Journal, 42: 548-557.*
- Henry-Unaeze, H. N. (2017). Update on food safety of monosodium glutamate (MSG)'. *Pathophysiology*, 24: 243–249.
- Hiai, S.; Oura, H. and Nakajima, T. (1976). Color reaction of some sapogenins with vanillin and sulfuric acid. *Planta Med.*, 29:116–22.
- Husarova, V. and Ostatnikova, D. (2013). Monosodium glutamate toxic effects and their implications for human intake: A Review'. *JMED Research*, 1-12.
- Hussein, A. S.; Alhadrami, G. A. and Khalil, Y. H. (1998). The use of dates and dates pits in broiler starter and finisher diets. *Bioresour Technol.*, 66:219–223.

- Kazmi, Z.; Fatima, I.; Perveen, S. and Malik, S. S. (2017). Monosodium glutamate: Review on clinical reports. *International Journal of Food Properties*, 20: S1807– S1815.
- Kumbhare, V.; Gajbe, U.; Singh, B.R. (2015) 'Histological & histochemical changes in the liver of adult rats treated with monosodium glutamate: a light microscopic study'. *World Journal of Pharmacy and Pharmaceutical Sciences*, 4(4): 898-911.
- Lopez-Miranda, V.; Soto, M. L.; Montenegro, J.A.; Uranga Ocio, A.; Vera, G and Herradon, E. (2015). Effects of chronic dietary exposure to monosodium glutamate on feeding behavior, adiposity, gastrointestinal motility and cardiovascular function in healthy adult rats. *Neurogastroenterol. Motil.*, 27: 1559-1570.
- Malik, V.T., Ahluwalia, P. (1994). Studies on the effect of monosodium glutamate (MSG) on various fractions of lipids and certain carbohydrate metabolic enzymes in liver and blood of adult male mice. *Toxicol Lett* 74: 69-77.
- Miliauskas, G.; Venskutonis, P. R. and van Beek, T. A. (2004). Screening of radical scavenging activity of some medicinal and aromatic plant extracts. *Food Chemistry*, 85(2):231-237.
- Miranda, R.A.; da Silva Franco, C. C.; de Oliveira, J. C.; Barella, L. F. and Tofolo, L.P. (2017). Cross-fostering reduces obesity induced by early exposure to monosodium glutamate in male rats. *Endocrine*, 55: 101-112.
- Mohammad T, Alireza J, Mohammad K, Amir S, Hamid Y, Saeid R, Maryam S, Zahra M. (2014). The Effect of Date Seed (*Phoenix dactylifera*) Extract on Paraoxonase and Arylesterase Activities in Hypercholesterolemic Rats. Jundishapur journal of natural pharmaceutical products. 9. 30-34. 10.17795/jjnpp-10368.
- Mohamed P.A., Mohamed S. A.; Radwan, R., and Mohamed, S. (2021). Toxicity of Monosodium Glutamate on Liver and Body Weight with the Protective Effect of Tannic Acid in Adult Male Rats. *Mansoura J. Forens. Med. Clin. Toxicol.*, *Vol. 29: 23-32.*

- Moldes, A. B.; Vecino, X. and Cruz, J. M. (2017). 6-Nutraceuticals and food additives. In: Pandey A, Sanromán MÁ, Du G, Soccol CR, Dussap C-G, editors. *Current Developments in Biotechnology and Bioengineering*,143-164.
- Nwaopara, A. O.; Odike, M. A. C.; Inegbenebor, U.; Nwaopara, S. O. and Ewere, G. I. (2008). A comparative study on the effects of excessive consumption of ginger, clove, red pepper and black pepper on the histology of the Kidney. *Pakistan Journal of Nutrition*, 7(2): 287 – 291.
- Nishikimi, M.; Rao, N. A.; and Yagi, K. (1972). The occurrence of superoxide anion in the reaction of reduced phenazine methosulfate and molecular oxygen. *Biochemical and Biophysical Research Communications*, 46: 849–853.
- Onakewhor, J. U.; Oforofuo, I. A. and Singh, S. P. (2017). Chronic administration of monosodium glutamate induces oligozoospermia and glycoen accumulation in Wistar rat testes. *Afr J Reprod Health, 2: 37-43*.
- Ortiz, G. G.; Bitzer-Quintero, O. K.; Zarate, C. B.; Rodriguez- Reynoso, S.; Larios-Arceo, F. and Velazquez-Brizuela, I. E. (2006). Monosodium glutamate-induced damage in liver and kidney: a morphological and biochemical approach. *Biomed Pharmacother.*, 60: 86-91.
- Othman, S. and Bin-Jumah, M. (2019). Histomorphological Changes in Mono-sodium Glutamate Induced Hepato-renal Toxicity in Mice. *International Journal of Pharmacology*, 15. 449-456. 10.3923/ijp.2019.449.456.
- Prastiwi, D. Djunaidi, A. and Partadiredja, G. (2015). High dosage of monosodium glutamate causes deficits of the motor coordination and the number of cerebellar Purkinje cells of rats. Hum. Exp. *Toxicol.*, *34: 1171-1179*.
- Prior, R. L.; Wu, X. and Schaich, K. (2005). Standardized Methods for the determination of antioxidant capacity and phenolics in foods and dietary supplements. *Journal of Agriculture and Food Chemistry*. 53:4290-4302.
- Qadir, A.; Singh, S.; Akhtar, J. and Ali, A. (2017). Phytochemical and GC-MS analysis of Saudi Arabian Ajwa variety of date seed oil and extracts obtained by the slow

pyrolysis method. Oriental Pharmacy and Experimental Medicine, 17. 10.1007/s13596-017-0257-y.

- Rahmani, A. H.; Aly, S. M.; Ali, H.; Babiker, A. Y.; Srikar, S. and Khan, A. A. (2014). Therapeutic effects of date fruits (Phoenix dactylifera) in the prevention of diseases via modulation of anti-inflammatory, antioxidant and anti-tumour activity. *International journal of clinical and experimental medicine*. 7(3): 483–491.
- Shivasharan, B. D.; Nagakannan, P.; Thippeswamy, B. S. and Veerapur, V. P. (2013). Protective effect of *Calendula* officinalis L. flowers against monosodium glutamate induced oxidative stress and excitotoxic brain damage in mice. *Indian J Clin Biochem.* 28: 292-298.
- Soliman, A.M. (2010). Extract of *coelatura aegyptiaca*, a freshwater clam, ameliorates hepatic oxidative stress induced by monosodium glutamate in rats. *African J. of Pharmacy and Pharmacology*, 5(3): 398-408.
- Suneetha, D.; Banda, S. D. T. and Ali, F. (2013). Antiobesity values of methanolic extract of Sapindus emariganatus on monosodium glutamate induced model in mice. *IJPPR.*, 14: 267-270.
- Ugur Calis, I.; Turgut Cosan, D.; Saydam, F.; Kerem Kolac, U.; Soyocak, A. and Kurt, H. (2016). The effects of monosodium glutamate and tannic acid on adult mice. *Iran Red Crescent Med J.*, 18: e37912.
- Umukoro, S.; Oluwole, G. O.; Olamijowon, H. E.; Omogbiya, A. I. and Eduviere, A. T. (2015). Effect of monosodium glutamate on behavioral phenotypes, biomarkers of oxidative stress in brain tissues and liver enzymes in mice. *World J Neurol. 5: 339-349.*
- Zhishen, J.; Mengcheng, T. and Jianming, W. (1999). The determination of flavonoid contents in mulberry and their scavenging effects on superoxide radicals. *Food Chemistry*, 64:555-559.